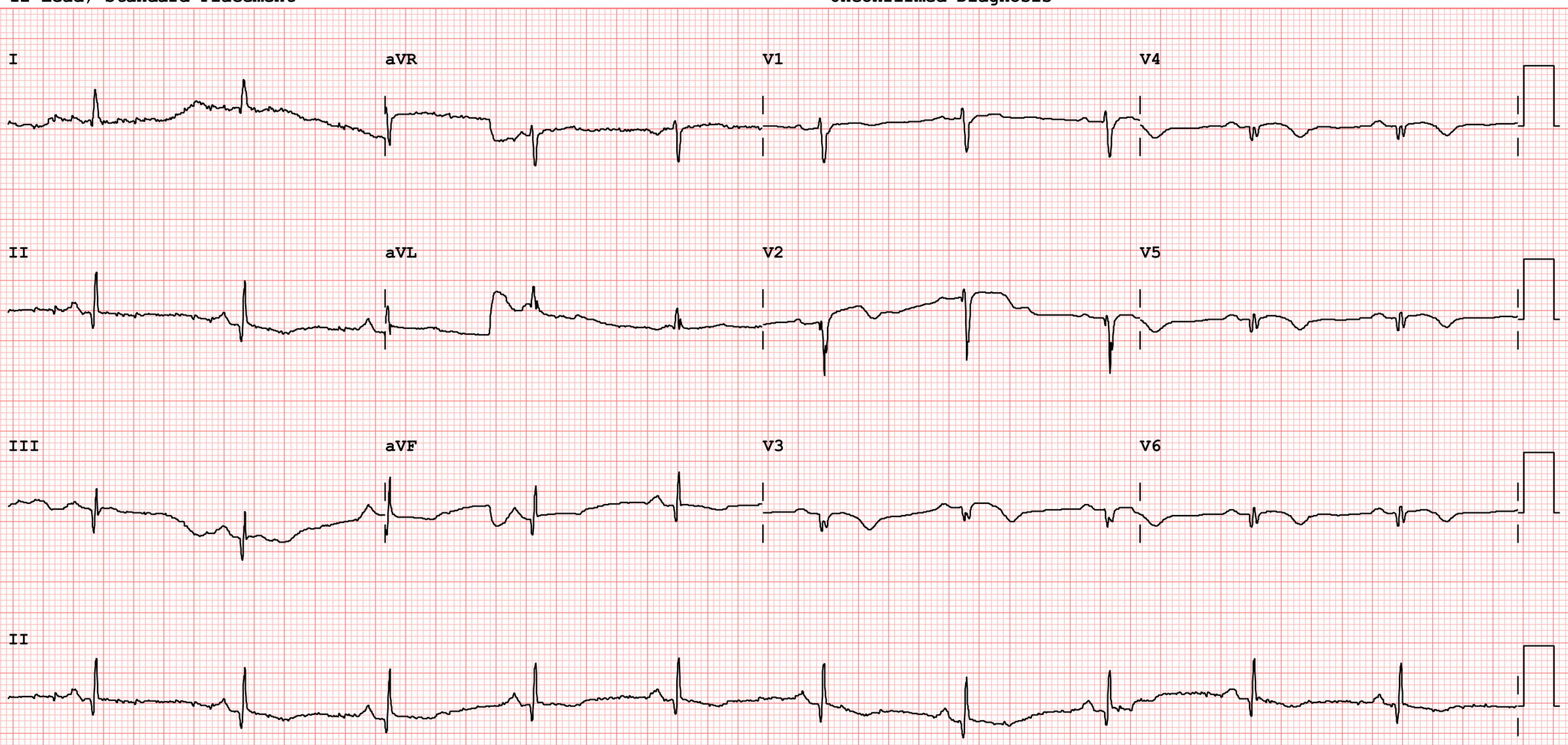
VANUKURI VENKATANARSAIAH 25/10/2021 10:59:31

70 Years Male SRINIVASA HEART CENTRE,HNK,WGL.

| | | | |
|---|---|---|---|
| Rate | 62 | . SINUS RHYTHM | normal P axis, V-rate 50- 99 |
| RR | 968 | . VENTRICULAR PREMATURE COMPLEX | V complex w/ short R-R interval |
| PR | 169 | . ANTEROLATERAL INFARCT, AGE INDETERMINATE | Q >35mS, flat/neg T, V3-V6,I,aVL |
| QRSD | 105 | | |
| QT | 450 | | |
| QTcB | 457 | | |
| QTcF | 455 | | |
| --AXIS-- | | | |
| P | 99 | | |
| QRS | 2 | | |
| T | 257 | | |

- ABNORMAL ECG -

12 Lead; Standard Placement Unconfirmed Diagnosis




Device: Speed: 25 mm/sec Limb: 10 mm/mV Chest: 10.0 mm/mV F 60~ 0.15-150 Hz 100B CL P?